

Spine imaging

MODALITY	PROCEDURE	REASON FOR STUDY	CPT
MRI	MR cervical without contrast	<ul style="list-style-type: none"> • Disc herniation • Fracture • Neck pain • Radiculopathy • Soft-tissue damage • Spinal stenosis • Trauma 	72141
MRI	MR thoracic without contrast	<ul style="list-style-type: none"> • Arthritis • Disc herniation • Fracture • Radiculopathy • Spinal cord injury • Spinal stenosis • Trauma • Upper/mid back pain 	72146
MRI	MR lumbar without contrast	<ul style="list-style-type: none"> • Disc bulges • Disc herniation • Incontinence • Low back pain • Radiculopathy • Spinal stenosis • Trauma 	72148
MRI	MR lumbar without and with contrast	<ul style="list-style-type: none"> • Cauda Equina Syndrome • Mass/lesion • Suspected disc space infection/osteomyelitis 	72158
MRI	MR sacrum/coccyx without contrast	<ul style="list-style-type: none"> • Injury • Pain 	72195
CT	CT cervical without contrast	<ul style="list-style-type: none"> • Arthritis • Disc herniation • Failed fusion • Infection 	72125
CT	CT lumbar without contrast	<ul style="list-style-type: none"> • Arthritis • Disc herniation • Failed fusion • Infection 	72131

Spine imaging

MODALITY	PROCEDURE	REASON FOR STUDY	CPT
X-RAY	XR cervical 2-3 views	<ul style="list-style-type: none"> • Neck pain • Suspected lesion • Upper extremity pain 	72040
X-RAY	XR cervical 4-5 views	<ul style="list-style-type: none"> • Neck pain • Suspected lesion • Upper extremity pain 	72050
X-RAY	XR cervical 6+ views	<ul style="list-style-type: none"> • Neck pain • Suspected lesion • Upper extremity pain 	72052
X-RAY	XR thoracic 2 views	<ul style="list-style-type: none"> • Back pain • Suspected lesion 	72070
X-RAY	XR thoracic 4+ views	<ul style="list-style-type: none"> • Back pain with thoracic cage pain • Suspected lesion 	72074
X-RAY	XR lumbar 2-3 views	<ul style="list-style-type: none"> • Back pain • Suspected lesion • Leg pain 	72100
X-RAY	XR lumbar 4+ views	<ul style="list-style-type: none"> • Back pain • Suspected lesion • Leg pain 	72110
X-RAY	XR lumbar complete with bending	<ul style="list-style-type: none"> • Back pain with or without leg pain, especially if symptoms increase with bending • Suspected lesion • Suspected lumbar instability 	72114
X-RAY	XR sacrum & Coccyx 2+ views	<ul style="list-style-type: none"> • Fracture • Pain or tenderness • Tumor 	72220

CPT codes are a copyright of the American Medical Association (AMA). If you cannot find what you are looking for, please reference the "AMA CPT Manual."

Effective dates: 1/1/2019-12/31/2019



**SCHEDULE
A PATIENT**

CENTER FOR DIAGNOSTIC IMAGING - BRUNSWICK
call **800.734.4132**

CENTER FOR DIAGNOSTIC IMAGING
at Redington Fairview General Hospital
call **800.734.4132**

MARSHWOOD IMAGING CENTER
call **207.883.3803**

DIAGNOSTIC IMAGING CENTER OF AUGUSTA
call **800.734.4132**

Diagnostic imaging exams

CREATED FOR OUR CHIROPRACTIC PARTNERS



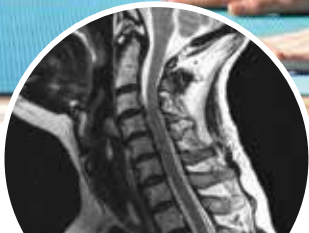

This document has been prepared by the specialized, board-certified radiologists who interpret patient exams for us. These specific diagnostic imaging exams are the most commonly ordered scans by the chiropractic community. This is not an all-inclusive list of all services we offer. Please call your preferred center with any questions.



**MORE
INFO**

For you: insideCDI.com
For your patients: myCDI.com



**SCHEDULE
A PATIENT**

**CENTER FOR DIAGNOSTIC
IMAGING - BRUNSWICK**
call **800.734.4132**

**CENTER FOR
DIAGNOSTIC IMAGING**
*at Redington Fairview
General Hospital*
call **800.734.4132**

**MARSHWOOD
IMAGING CENTER**
call **207.883.3803**

**DIAGNOSTIC IMAGING
CENTER OF AUGUSTA**
call **800.734.4132**

Musculoskeletal imaging

MODALITY	PROCEDURE	REASON FOR STUDY	CPT
MRI	MR ankle without contrast	<ul style="list-style-type: none"> • Avascular necrosis • Infection • Ligament tear • Tendon tear • Tumor/mass 	73721
MRI	MR elbow without contrast	<ul style="list-style-type: none"> • Avascular necrosis • Infection • Ligament tear • Tendon tear • Tumor/mass 	73221
MRI	MR foot without contrast	<ul style="list-style-type: none"> • Avascular necrosis • Infection • Ligament tear • Tendon tear • Tumor/mass 	73718
MRI	MR hip unilateral without contrast	<ul style="list-style-type: none"> • Avascular necrosis • Infection • Tumor/mass 	73721
MRI	MR knee without contrast	<ul style="list-style-type: none"> • Arthritis • Avascular necrosis • Damaged cartilage, ligaments or tendon • Decreased range of motion • Infection • Meniscus tear • Pain • PCL/ACL tear • Swelling • Tumor/mass 	73721
MRI	MR pelvis (bone) without contrast	<ul style="list-style-type: none"> • Fracture • Sacral/coccyx disorder • SI joint pain 	72195
MRI	MR shoulder without contrast	<ul style="list-style-type: none"> • Arthritis • Decreased range of motion • Fracture • Labral tear • Pain • Rotator cuff tear 	73221
MRI	MR tibia/fibula unilateral without contrast	<ul style="list-style-type: none"> • Infection • Mass • Tumor 	73718
MRI	MR SI joints without contrast	<ul style="list-style-type: none"> • SI joint pain 	72195

Musculoskeletal imaging

MODALITY	PROCEDURE	REASON FOR STUDY	CPT
MRI	MR Upper Extremity Joint with contrast	<ul style="list-style-type: none"> • Cancer • Infection • Mass • Metastases • Pain • Tumor 	73218
MRI	MR wrist without contrast	<ul style="list-style-type: none"> • Arthritis • Injury • Pain • Swelling 	73221
X-RAY	XR ankle 3 views	<ul style="list-style-type: none"> • Arthritis • Bone spurs • Congenital abnormalities • Fractures • Infection • Tendinitis • Tumors 	73610
X-RAY	XR elbow 3 views	<ul style="list-style-type: none"> • Arthritis • Bone spurs • Congenital abnormalities • Fractures • Infection • Tendinitis • Tumors 	73080
X-RAY	XR finger(s) 2 views	<ul style="list-style-type: none"> • Arthritis • Fracture • Inflammation • Tumor 	73140
X-RAY	XR foot 3 views	<ul style="list-style-type: none"> • Arthritis • Fracture • Inflammation • Tumor 	73630
X-RAY	XR hand 3 views	<ul style="list-style-type: none"> • Arthritis • Bone spurs • Congenital abnormalities • Fractures • Infection • Tendinitis • Tumors 	73130
X-RAY	XR hip bilateral 2 views	<ul style="list-style-type: none"> • Arthritis • Bone spurs • Congenital abnormalities • Fractures • Infection • Tendinitis • Tumors 	73521

Musculoskeletal imaging

MODALITY	PROCEDURE	REASON FOR STUDY	CPT
X-RAY	XR hip unilateral 2 views	<ul style="list-style-type: none"> • Arthritis • Hip dysplasia • Post-operative review 	73502
X-RAY	XR pelvis 1-2 views	<ul style="list-style-type: none"> • Arthritis • Fracture • Inflammation • Tumor 	72170
X-RAY	XR ribs unilat 3 views	<ul style="list-style-type: none"> • Fracture 	71101
X-RAY	XR shoulder 2 views	<ul style="list-style-type: none"> • Rotator cuff tear • Swelling • Tenderness 	73030
X-RAY	XR tibia/fibula 2 views	<ul style="list-style-type: none"> • Arthritis • Fracture • Inflammation • Tumor 	73590
X-RAY	XR wrist 3 views	<ul style="list-style-type: none"> • Arthritis • Bone spurs • Congenital abnormalities • Fractures • Infection • Tendinitis • Tumors 	73110



For you: insideCDI.com
 For your patients: myCDI.com